

FIG. 19A

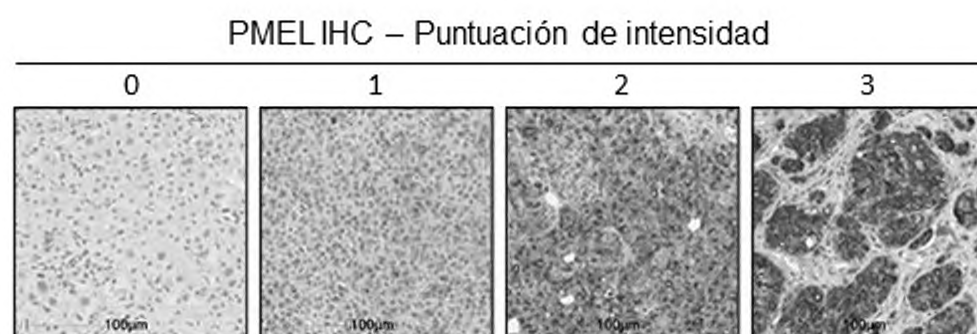

FIG. 19B

Proporción de puntuación de PMEL en una cohorte de pacientes con melanoma uveal metastásico



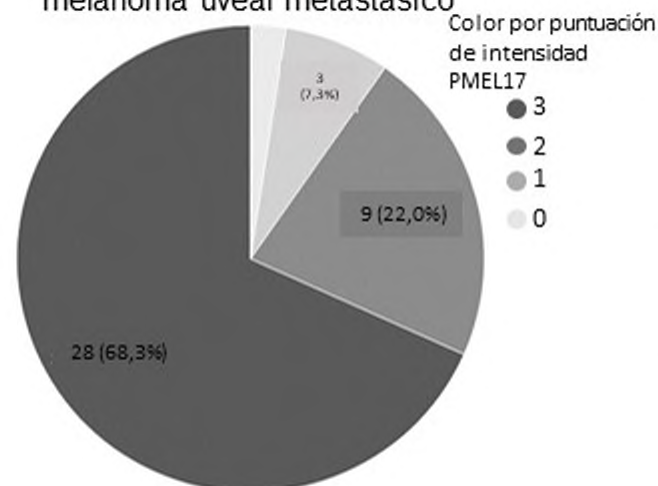

C

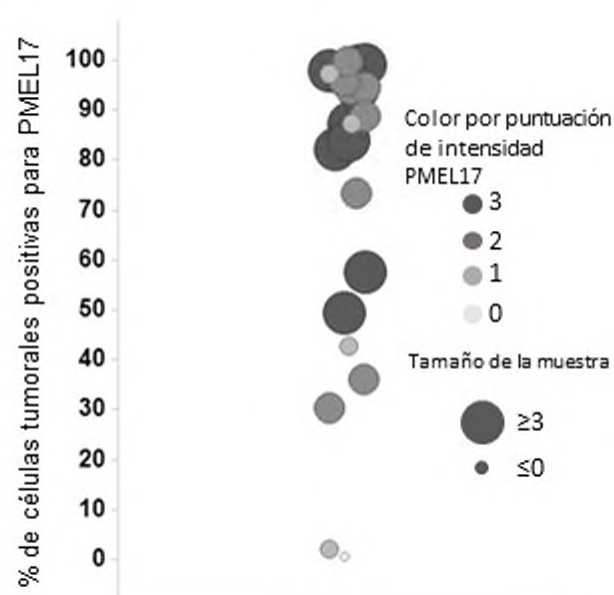

FIGURA 19